

PATIENT

Hazel Bogart

SPECIES

Feline

BREED

DSH

SEX

Female Spayed

AGE

2 years

WEIGHT

6.6lbs

INTERPRETED BY

Maggie Machen Lamy,
DVM, DACVIM
(Cardiology)

IMAGING PERFORMED BY

Jessican Bailes, DVM

HOSPITAL NAME

All Creatures Great &
Small Veterinary Clinic

REFERRING VET

Dr. Sadahiro

INVOICE

47407

DATE

4/2/26

PRESENTING CLINICAL SIGNS

History: Recheck echo. Grade 4/6 heart murmur. Doing well. ECG: NSF.
-Pertinent previous echo findings (4/2025 MML): VSD with mild LA and LV. LA: 1.3, LV: 1.4.

ECHOCARDIOGRAM FINDINGS

2D, m-mode, color flow and doppler imaging is available. The left ventricular wall is normal in dimension. The LV chamber is mildly increased for this body size. A perimembranous VSD is seen on spectral doppler (difficult to visualize on multimodal imaging). The shunt is left to right; max velocity 5.3m/s. No obvious right to left flow identified. The left atrium is mildly increased in size. The right atrium is normal in size. The right ventricle appears normal. The MPA is mildly dilated. The mitral valve is normal in structure and mobility. No MR. Mild to moderate TR. Blood flow through the LVOT is normal in velocity. Blood flow through RVOT is normal. No AI or PI. There is no pleural or pericardial effusion seen.

CARDIAC CHART

FELINE CARDIAC PARAMETERS	BODY WEIGHT (kg)	HR (BPM)	IVSd (cm) <small>(Moise, Pipers)</small>	LVIDd (cm) <small>(Moise, Pipers)</small>	LVWd (cm) <small>(Moise, Pipers)</small>	FS (%)	EF (%)
NORMAL PARAMETER	-----	150-240	0.35-0.55	<2 (mean 1.5)	3.5-0.55	35-67	80-100
PATIENT	3.0	NM	0.45	1.55	0.45	43	77
FELINE CARDIAC PARAMETERS	LA/AO <small>(Boon)</small>	LA/AO HEART BASE <small>(Swe) (Abbott)</small>	LA 2D short axis Base view (cm) <small>(Abbott)</small>		LVOT VEL (m/s)	RVOT VEL (m/s)	E max (m/s)
NORMAL	<1.5	<1.3	<1.2		<1.6	<1.3	<0.9
PATIENT	NM	1.5	1.3		1.3	1.5	NM

**Note: All measurements based upon multi-modal images and methods. An average value is reported.
Adapted from June Boon, Veterinary Echocardiography, 1998
Abbott J & MacLean H JVIM 2006;20: 111-119, Moise et al. Am J Vet Res 47:1476, 1986. Pipers et al. Am J Vet Res 40:882, 1979.*

INTERPRETATION OF THE FINDINGS & FURTHER RECOMMENDATIONS

Compared to the prior study, findings are similar. Mild LA and LV dilation are unchanged, which is good news. The VSD remains high velocity and left to right, and no additional issues have developed.

Given these findings, no medications are clearly indicated. Serial monitoring is advised lifelong to help predict long-term outcome. Prognosis remains guarded; however, as the rate of progression with subclinical congenital disease is highly variable. Patient will always remain at risk for development of congestive signs, arrhythmias and/or sudden death in the future.

Anesthetic risk is considered mild at this time; however, judicious IV fluid rates are advised to avoid fluid overload. Additionally, drugs that stimulate heart rate should be avoided unless



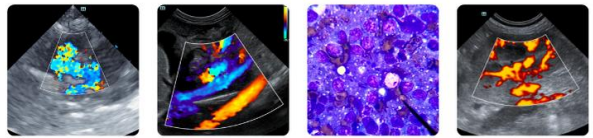

PATIENT

Hazel Bogart

SPECIES

Feline

BREED

DSH

SEX

Female Spayed

AGE

2 years

WEIGHT

6.6lbs

INTERPRETED BY

Maggie Machen Lamy,
DVM, DACVIM
(Cardiology)

IMAGING PERFORMED BY

Jessican Bailes, DVM

HOSPITAL NAME

All Creatures Great &
Small Veterinary Clinic

REFERRING VET

Dr. Sadahiro

INVOICE

47407

DATE

4/2/26

clinically necessary (glycopyrrolate, atropine). **A screening ECG is recommended prior to procedure however, as interventricular conduction abnormalities can be seen with septal defects.** A reasonable protocol includes opioid/benzodiazepine premedication, propofol induction, isoflurane maintenance.

Monitor at home for any associated clinical signs, including respiratory changes or signs of a thrombus.

Recommend a recheck echocardiogram in 1 year, sooner if any clinical signs arise.

IMAGES



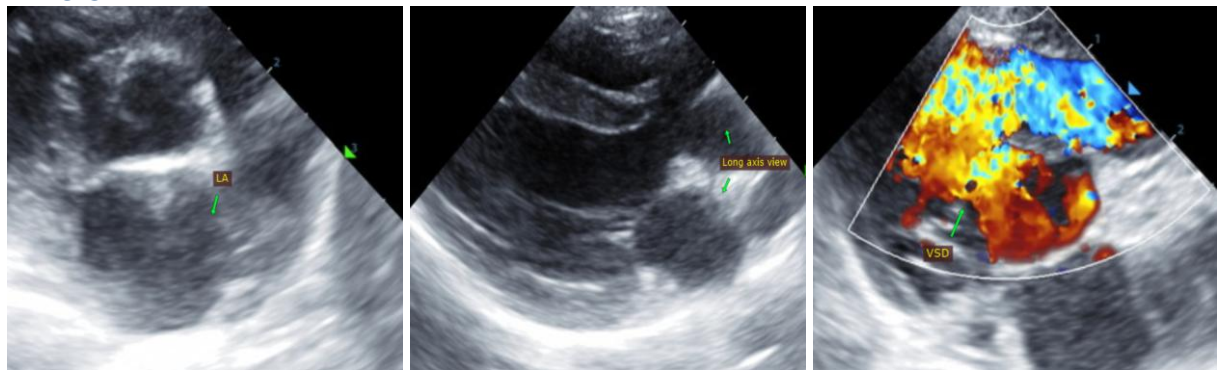

The information and recommendations provided are based on the images presented by the referring veterinarian. No evaluation can be communicated regarding pathology that was not visible in the image/video clips provided.

Thank you for this referral. This report was generated using transcription software, and minor dictation errors may be present. If the clinical or image interpretation does not parallel your findings or if I can be of any further assistance, please contact me.

Maggie Machen Lamy, DVM
Diplomate of the American College of Veterinary Internal Medicine (Cardiology)
info@sonopath.com